Prior visit

Current visit

Current visit + PIXYL

5-May-2022



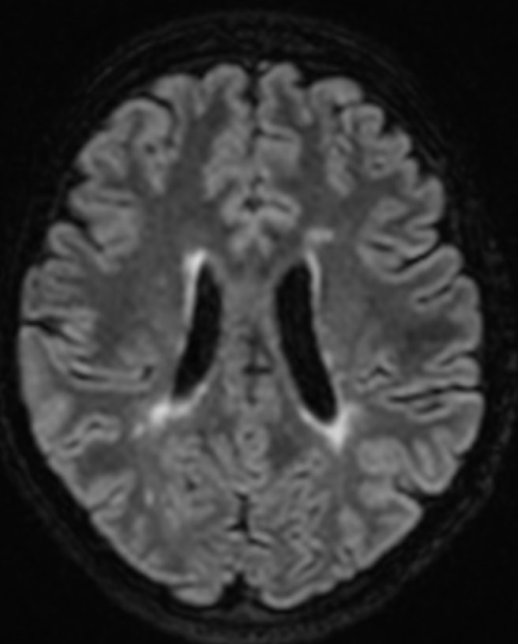

PIXYL PRIOR



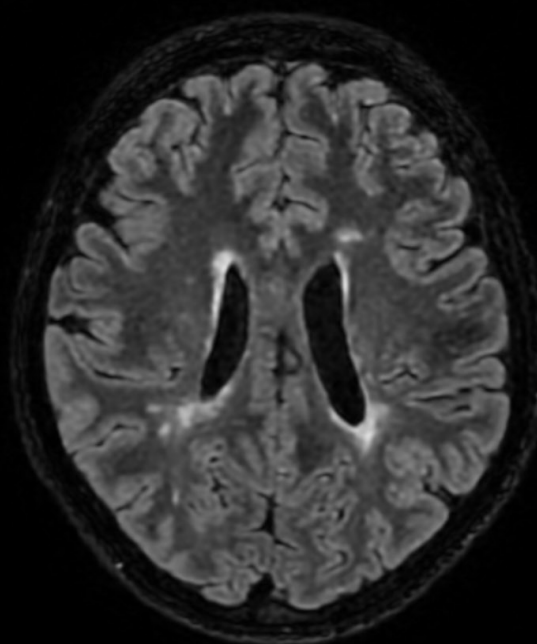

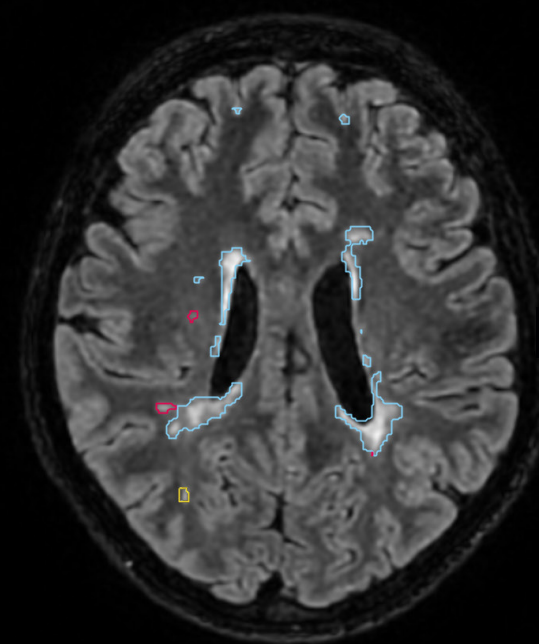

New
Enlarging
Stable

Current visit

Cortex
Ventricles
Thalami
Hippocampi

Current visit
+
PIXYL

